### Case Report

# Rapidly Deteriorating Degenerative Cervical Myelopathy Following Ventricular Shunt Revision for Hydrocephalus: Case Report

Tanzil Rujeedawa, BA; Oliver Mowforth, MA, MB BChir, MSt, MRCS; Mark Kotter, MD, MPhil, PhD; Benjamin Davies, BSc, MPhil, MRCS

Division of Neurosurgery, Department of Clinical Neurosciences, University of Cambridge, Cambridge, United Kingdom

#### **Corresponding Author:**

Benjamin Davies, BSc, MPhil, MRCS Division of Neurosurgery Department of Clinical Neurosciences University of Cambridge The Old Schools, Trinity Ln Cambridge, CB2 1TN United Kingdom Phone: 1 44 01223 337733 Email: <u>benjamin.davies4@nhs.net</u>

# Abstract

A female patient in her early 40s presented with a several-month history of gait unsteadiness and dragging her left leg. She had a background of congenital hydrocephalus, treated with a ventriculoatrial shunt. On examination, she had increased tone and brisk reflexes in the lower limbs and a positive Hoffmann sign. A computed tomography (CT) scan and shunt series x-rays identified hydrocephalus secondary to a disconnected shunt. Magnetic resonance imaging (MRI) of her cervical spine was also performed as part of the workup for her presenting symptoms and demonstrated features compatible with degenerative cervical myelopathy (DCM). The patient subsequently underwent a shunt revision. Following the operation, her walking and hand function deteriorated over a period of several weeks. She consequently underwent an anterior cervical decompression and fusion for DCM, which partially improved her symptoms. The sequence of events suggests that the shunt surgery may have precipitated a worsening of the DCM. Possible explanations include spinal cord injury related to neck extension or hypoperfusion during intubation and general anesthesia or the loss of cerebrospinal fluid cushioning following the reinstitution of effective cerebrospinal fluid shunting. Surgeons should be alert to this possibility and offer prompt surgical intervention for DCM if required.

(Interact J Med Res 2023;12:e48222) doi: 10.2196/48222

# KEYWORDS

cervical myelopathy; ossification of posterior longitudinal ligament; spondylosis; disk herniation; stenosis; spine; spinal; neck; disk; myelopathy; case; cervical; woman; women; ligament; gait

# Introduction

Degenerative cervical myelopathy (DCM) is the umbrella term for a range of chronic spinal injuries caused by cervical stenosis due to degenerative or congenital pathology [1,2]. DCM presents with motor or sensory dysfunction in the upper or lower limbs, such as the loss of dexterity, paresthesia and imbalance, pain, and bladder and bowel dysfunction [3]. We report the case of a patient with worsening DCM following the treatment of coexisting hydrocephalus.

# Case Report

A previously independent, self-employed female patient in her early 40s with congenital hydrocephalus presented with a

```
https://www.i-jmr.org/2023/1/e48222
```

RenderX

dragging left leg and an abnormal gait for several months. There were no upper limb symptoms. On examination, there was increased tone and brisk reflexes in the lower limbs and a positive Hoffmann sign. Power and sensation were normal. She had an intracranial ventriculoatrial shunt, first inserted at 8 months old with 3 subsequent revisions. It was last revised when she was 15 years old. She is a married housekeeper with depression and anxiety, has never smoked, and does not drink alcohol.

Magnetic resonance imaging (MRI) of her cervical spine demonstrated cord compression at C3/4 and C5/6 with T2 signal hyperintensity within the spinal cord (Figure 1), confirming a diagnosis of DCM. However, the shunt series x-rays also demonstrated the disconnection of the distal shunt catheter at

the level of the external auditory meatus (Figure 2 C). A computed tomography (CT) head scan demonstrated that the lateral and third ventricles were minimally enlarged compared to the most recent CT scan performed less than 1 year earlier and were dilated compared to a previous scan 13 years earlier (Figures 2 A and B). There was no periventricular interstitial oedema or sulcal effacement.

Based on the above investigations, diagnoses of hydrocephalus secondary to shunt dysfunction and DCM were made. The shunt revision was prioritized, taking place within the next 3 weeks. The ventriculoatrial shunt was replaced with a ventriculoperitoneal shunt in an uncomplicated procedure. Figure 3 illustrates the changes in blood pressure during the procedure. It is unclear whether precautions were taken with the cervical spine during intubation, such as fiberoptic intubation. A postoperative CT scan confirmed satisfactory ventricular catheter placement and a reduction in ventricular size. The patient was referred to spinal surgery for the management of her DCM following discharge.

While awaiting an outpatient appointment, the patient experienced a progressive deterioration in her mobility, becoming unable to stand or walk without assistance due to unsteadiness and struggling to use her hands. This led to 2 falls. The patient attended the emergency department. On examination, she had a spastic tetraparesis with urinary urgency and frequency, alongside C7 numbness. Her Modified Japanese Orthopaedic Association (mJOA) score was 9 (2+4+1+2). A CT head scan excluded shunt malfunction. She underwent anterior cervical decompression and fusion (C3/4 and C5/6), with good postoperative recovery. Postoperative imaging is demonstrated in Figure 4. At her 12-month follow up, her mJOA score had recovered to 12 (4+4+2+2). She was able to walk independently, fasten the buttons on her clothes, and peel vegetables but was unable to return to full-time employment. This was unchanged at 24 months. A summary of the timeline of events is illustrated in Figure 5.

Figure 1. Investigations supporting a diagnosis of degenerative cervical myelopathy: (A) sagittal T2 MRI; (B) C3/4 axial T2 MRI; and (C) C5/6 axial T2 MRI. The MRI was performed 1 month before shunt revision. MRI: magnetic resonance imaging.

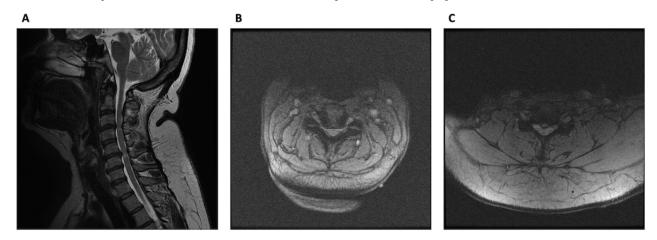

Figure 2. Investigations supporting hydrocephalus and shunt dysfunction: (A) CT scan from 13 years before the revision; (B) CT scan 1 month before the revision; and (C) shunt series x-ray 1 month before the revision. CT: computed tomography.

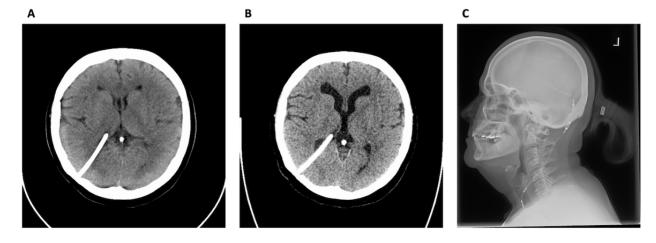

RenderX

Figure 3. Graph demonstrating the changes in noninvasive blood pressure (NIBP), mean NIBP, and pulse over the duration of the procedure.

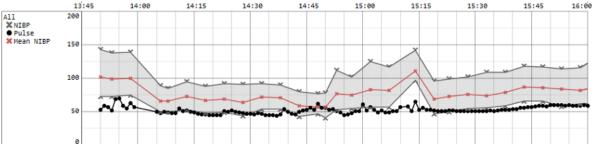

Figure 4. Postoperative x-ray of the cervical spine.

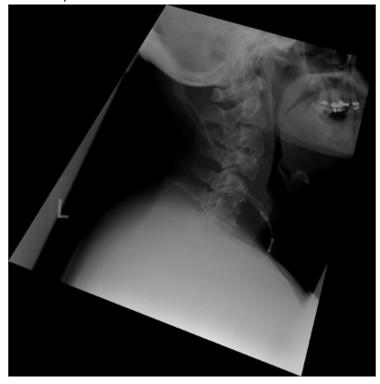

Figure 5. Timeline of events. DCM: degenerative cervical myelopathy; MRI: magnetic resonance imaging; VA: ventriculoatrial; VP: ventriculoperitoneal.

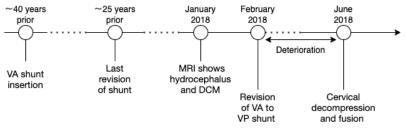

### **Ethical Considerations**

Ethics review board assessment was not required. The patient was given a copy of the manuscript and has consented to publication.

# Discussion

The case describes a patient with both hydrocephalus and DCM. Based on her clinical presentation, the management of the hydrocephalus was prioritized. This coincided with a rapid deterioration in the DCM. Given that DCM is a chronic and progressive condition, it is possible that this was coincidental. However, in early, mild stages of DCM, rapid deterioration is

```
https://www.i-jmr.org/2023/1/e48222
```

XSL•F() RenderX unusual without a trigger. This raises the question as to whether the treatment of hydrocephalus may have inadvertently precipitated a worsening of the DCM. However, it should be noted that other neurological pathology such as hydrocephalus may confound the use of mJOA score as an assessment of DCM severity.

We propose 2 potential mechanisms to explain how shunt surgery might have triggered a deterioration in DCM. The first mechanism is due to general anesthesia, either through neck manipulation for intubation or spinal cord hypoperfusion. Ordinarily, the neck is hyperextended to facilitate intubation. This increases the loading on the spinal cord via stretch but also reduces the spinal canal diameter. For an individual with a

normal cervical spine, this has no consequence [4]. However, in patients with cervical stenosis, this could lead to further injury [4] and hypoperfusion [5-7]. Furthermore, anesthetic agents commonly precipitate reductions in blood pressure, which is often most profound during induction and intubation. Chronic hypoperfusion is considered a key feature of DCM, particularly at more advanced stages [8]. Clinical series have shown that DCM can be associated with hypertension that resolves following surgical treatment [9]. This is hypothesized to represent autoregulation [9,10]. Therefore, falls in systolic blood pressure could potentially contribute to the worsening of DCM secondary to hypoperfusion. Generally, anesthetic precautions such as intubation in the neutral position and arterial blood pressure control are taken in patients with DCM; it is unclear how much precaution was taken in this case.

An alternative hypothesis is that the elevated cerebrospinal pressure and volume was protective and that its diversion exacerbated the loading mechanism driving spinal cord injury.

At this stage, which theory or combination of theories explains the deterioration remains uncertain. The perioperative anesthetic management raises concerns but would not explain a body of (albeit low quality) evidence describing similar problems following cerebrospinal diversion, nor importantly a delayed and progressive deterioration of her DCM in the weeks to months after discharge following shunt surgery. Surgical outcomes for DCM are strongly influenced by baseline disability. Put simply, the goal is to offer surgery when the benefits are known to outweigh the risks, but before there is irreversible damage. While the etiology remains uncertain, it is therefore impossible to suggest whether a different course of action should have been followed. The isolated lower limb presentation of imbalance could very reasonably be associated with the radiologically demonstrated shunt dysfunction. Even in the absence of an alternative diagnosis, for mild levels of impairment, DCM guidelines would suggest surveillance in the first instance. Therefore, in a patient with congenital hydrocephalus for whom shunt revisions had been required and with radiologically confirmed shunt dysfunction, a shunt revision would be the priority. The learning point at this stage is therefore to be aware of the potential risk of DCM deterioration, in order to intervene promptly if necessary.

### Conclusion

This case serves as a reminder that the goal in DCM is to offer surgery when the benefits are known to outweigh the risks, but before there is irreversible damage. While the etiology remains uncertain, given that surgical outcomes for DCM are strongly influenced by baseline disability and symptom duration, surgeons should be alert to the possibility of other surgery, and in particular cerebrospinal diversion, being associated with worsening DCM.

# Acknowledgments

BD is supported by a National Institute for Health Research (NIHR) Clinical Doctoral Fellowship. OM is supported by an Academic Clinical Fellowship at the University of Cambridge. The views expressed in this publication are those of the authors and not necessarily those of the National Health Service (NHS), NIHR, or Department of Health.

### **Authors' Contributions**

TR, OM, and BD contributed to manuscript drafting and preparation. OM and BD contributed to conceptualization. MK contributed to manuscript review.

### **Conflicts of Interest**

None declared.

### References

- Davies BM, Khan DZ, Barzangi K, Ali A, Mowforth OD, Nouri A, et al. We choose to call it 'degenerative cervical myelopathy': findings of AO Spine RECODE-DCM, an international and multi-stakeholder partnership to agree a standard unifying term and definition for a disease. Global Spine J 2022 Jun 29:21925682221111780 [FREE Full text] [doi: 10.1177/21925682221111780] [Medline: 35769029]
- 2. Davies BM, Mowforth OD, Smith EK, Kotter MR. Degenerative cervical myelopathy. BMJ 2018 Feb 22;360:k186 [FREE Full text] [doi: 10.1136/bmj.k186] [Medline: 29472200]
- Davies BM, McHugh M, Elgheriani A, Kolias AG, Tetreault LA, Hutchinson PJA, et al. Reported outcome measures in degenerative cervical myelopathy: a systematic review. PLoS One 2016 Aug 2;11(8):e0157263 [FREE Full text] [doi: 10.1371/journal.pone.0157263] [Medline: 27482710]
- 4. Gadomski BC, Hindman BJ, Page MI, Dexter F, Puttlitz CM. Intubation biomechanics: clinical implications of computational modeling of intervertebral motion and spinal cord strain during tracheal intubation in an intact cervical spine. Anesthesiology 2021 Dec 01;135(6):1055-1065 [FREE Full text] [doi: 10.1097/ALN.00000000004024] [Medline: 34731240]
- Delamarter RB, Sherman J, Carr JB. Pathophysiology of spinal cord injury. recovery after immediate and delayed decompression. J Bone Joint Surg Am 1995 Jul;77(7):1042-1049 [FREE Full text] [doi: 10.2106/00004623-199507000-00010] [Medline: 7608226]
- 6. Durga P, Sahu BP. Neurological deterioration during intubation in cervical spine disorders. Indian J Anaesth 2014 Nov;58(6):684-692 [FREE Full text] [doi: 10.4103/0019-5049.147132] [Medline: 25624530]

- Dinsmore J, Bacon RC, Hollway TE. The effect of increasing degrees of spinal flexion on cerebrospinal fluid pressure. Anaesthesia 1998 May;53(5):431-434 [FREE Full text] [doi: 10.1046/j.1365-2044.1998.00333.x] [Medline: 9659014]
- Davies BM, Mowforth O, Gharooni AA, Tetreault L, Nouri A, Dhillon RS, et al. A new framework for investigating the biological basis of degenerative cervical myelopathy [AO Spine RECODE-DCM Research Priority Number 5]: mechanical stress, vulnerability and time. Global Spine J 2022 Feb;12(1\_suppl):78S-96S [FREE Full text] [doi: 10.1177/21925682211057546] [Medline: 35174728]
- Li P, Wei Z, Zhang H, Zhang K, Li J. Effects of decompressive operation on cardiac autonomic regulation in patients with cervical spondylotic myelopathy: analysis of blood pressure, heart rate, and heart rate variability. Eur Spine J 2019 Aug;28(8):1864-1871 [FREE Full text] [doi: 10.1007/s00586-019-05972-9] [Medline: 31011802]
- Liu H, Wang H, Wu L, Wang S, Yang Z, Ma R, et al. Effects of decompressive cervical surgery on blood pressure in cervical spondylosis patients with hypertension: a time series cohort study. BMC Surg 2016 Jan 06;16:2 [FREE Full text] [doi: 10.1186/s12893-015-0117-y] [Medline: 26738624]

### Abbreviations

CT: computed tomography DCM: degenerative cervical myelopathy mJOA: Modified Japanese Orthopaedic Association MRI: magnetic resonance imaging

Edited by T de Azevedo Cardoso; submitted 16.04.23; peer-reviewed by A Nouri, BD Elder; comments to author 13.06.23; revised version received 06.07.23; accepted 24.07.23; published 28.08.23

<u>Please cite as:</u> Rujeedawa T, Mowforth O, Kotter M, Davies B Rapidly Deteriorating Degenerative Cervical Myelopathy Following Ventricular Shunt Revision for Hydrocephalus: Case Report Interact J Med Res 2023;12:e48222 URL: <u>https://www.i-jmr.org/2023/1/e48222</u> doi: <u>10.2196/48222</u> PMID: <u>37639306</u>

©Tanzil Rujeedawa, Oliver Mowforth, Mark Kotter, Benjamin Davies. Originally published in the Interactive Journal of Medical Research (https://www.i-jmr.org/), 28.08.2023. This is an open-access article distributed under the terms of the Creative Commons Attribution License (https://creativecommons.org/licenses/by/4.0/), which permits unrestricted use, distribution, and reproduction in any medium, provided the original work, first published in the Interactive Journal of Medical Research, is properly cited. The complete bibliographic information, a link to the original publication on https://www.i-jmr.org/, as well as this copyright and license information must be included.

